Dermatofibroma or Combined Nevus?

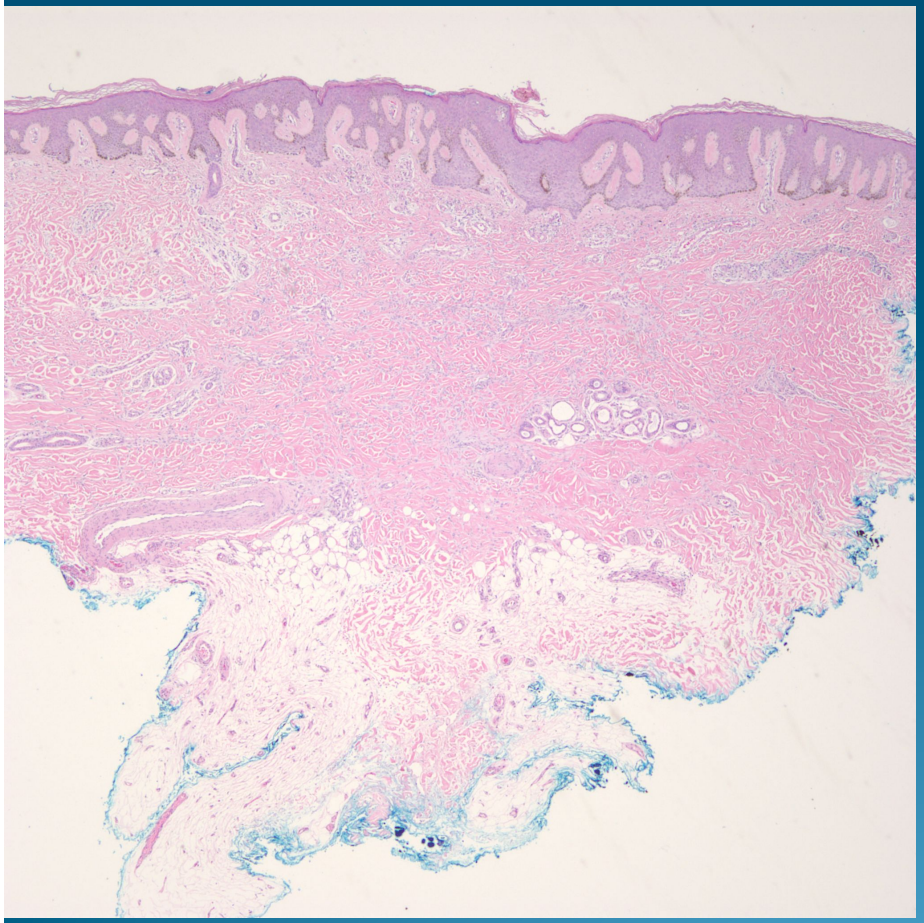

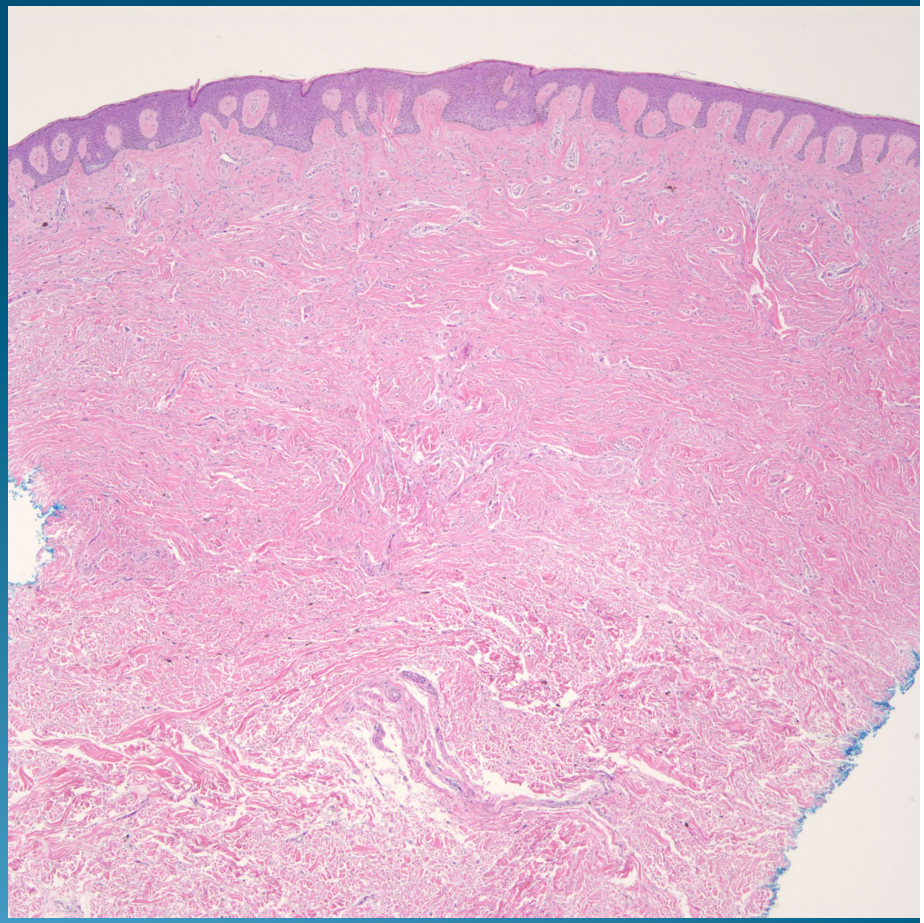

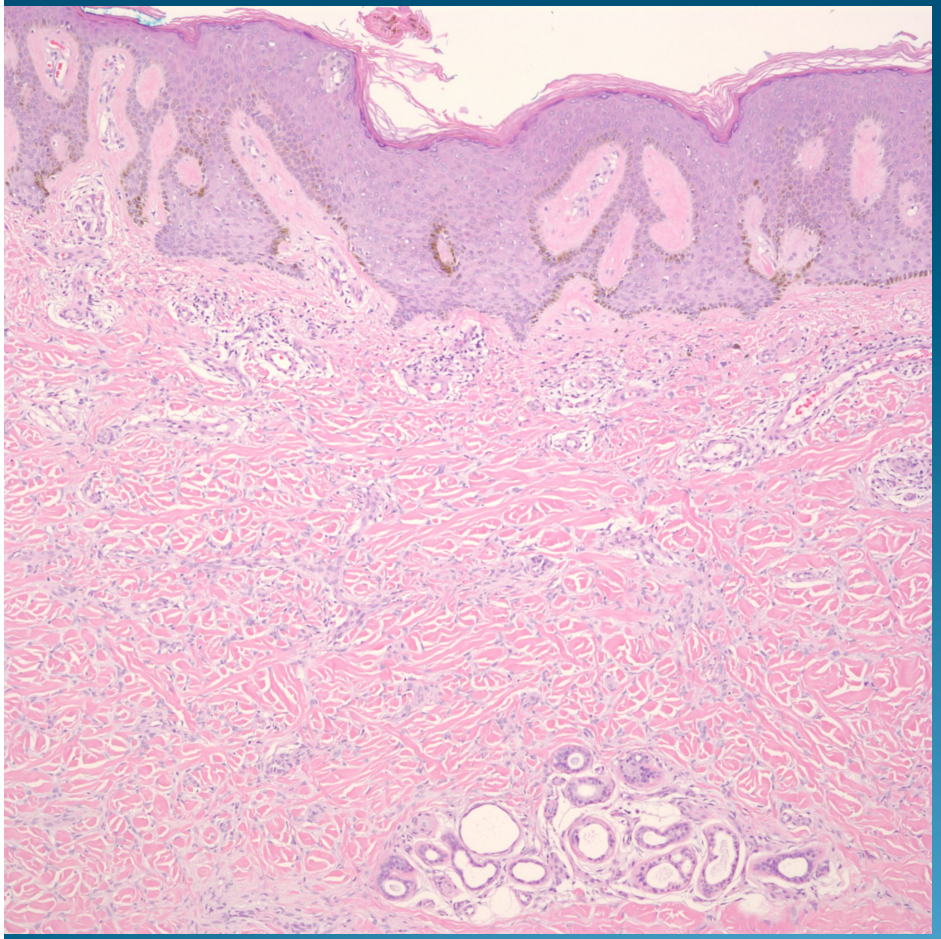

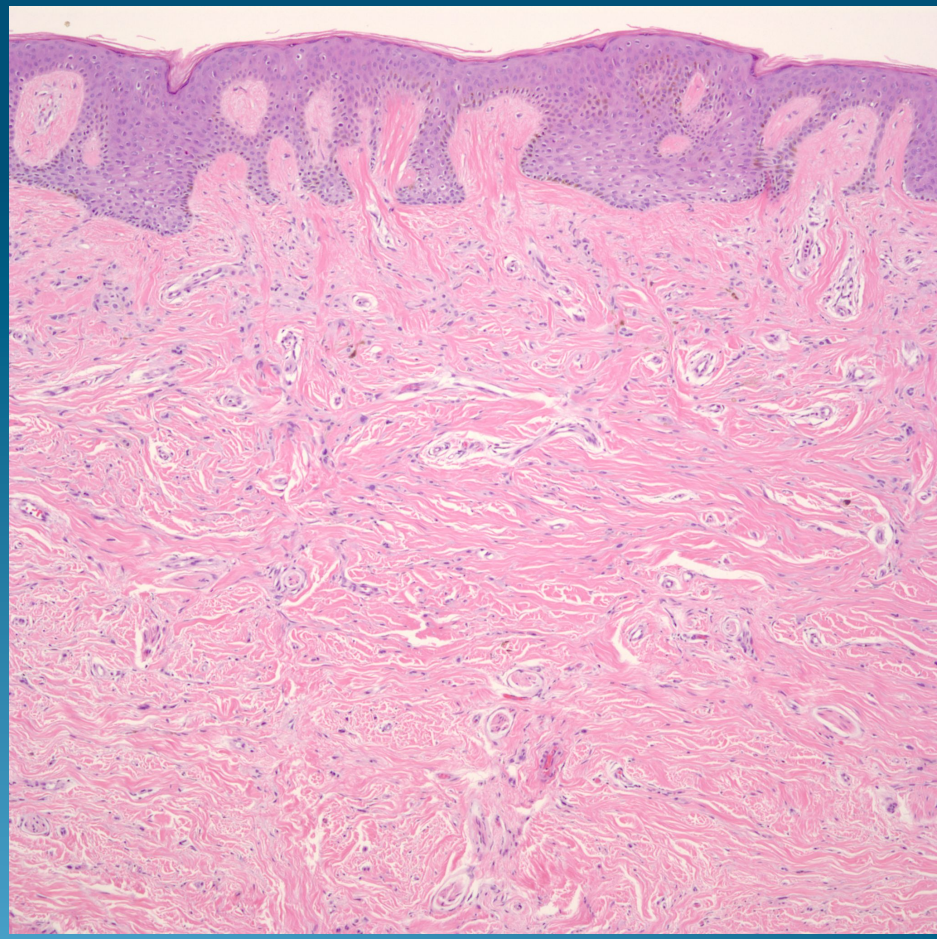

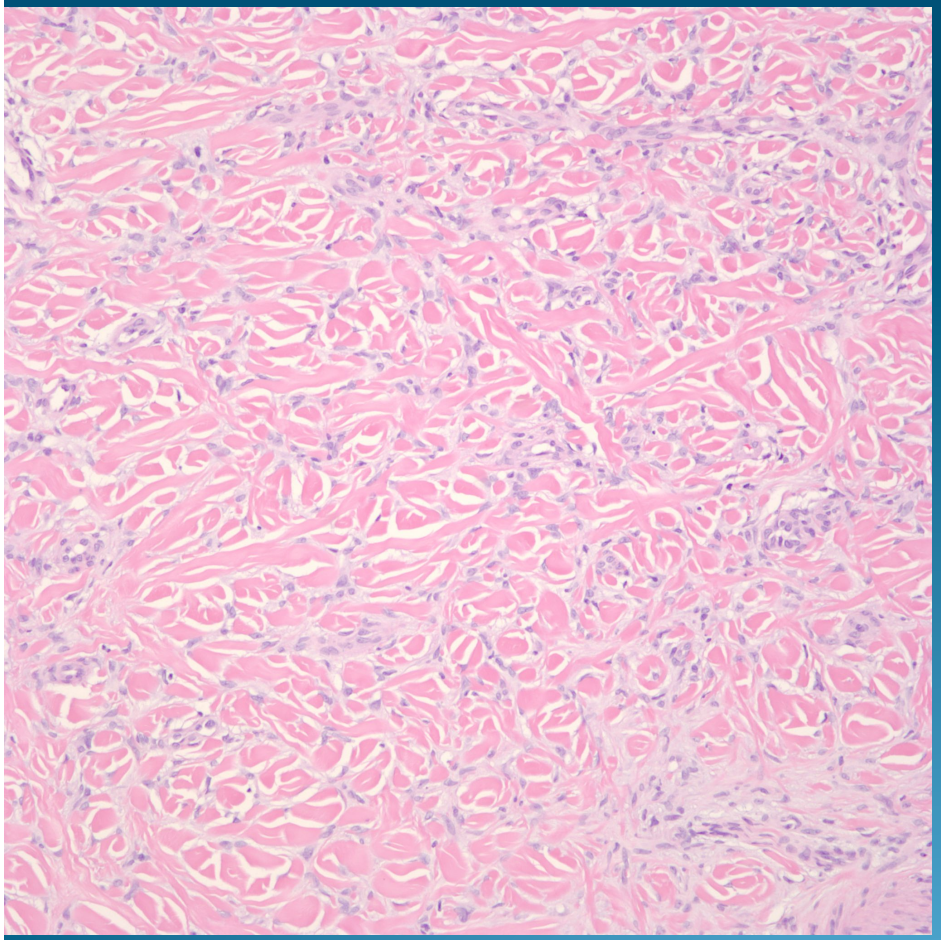

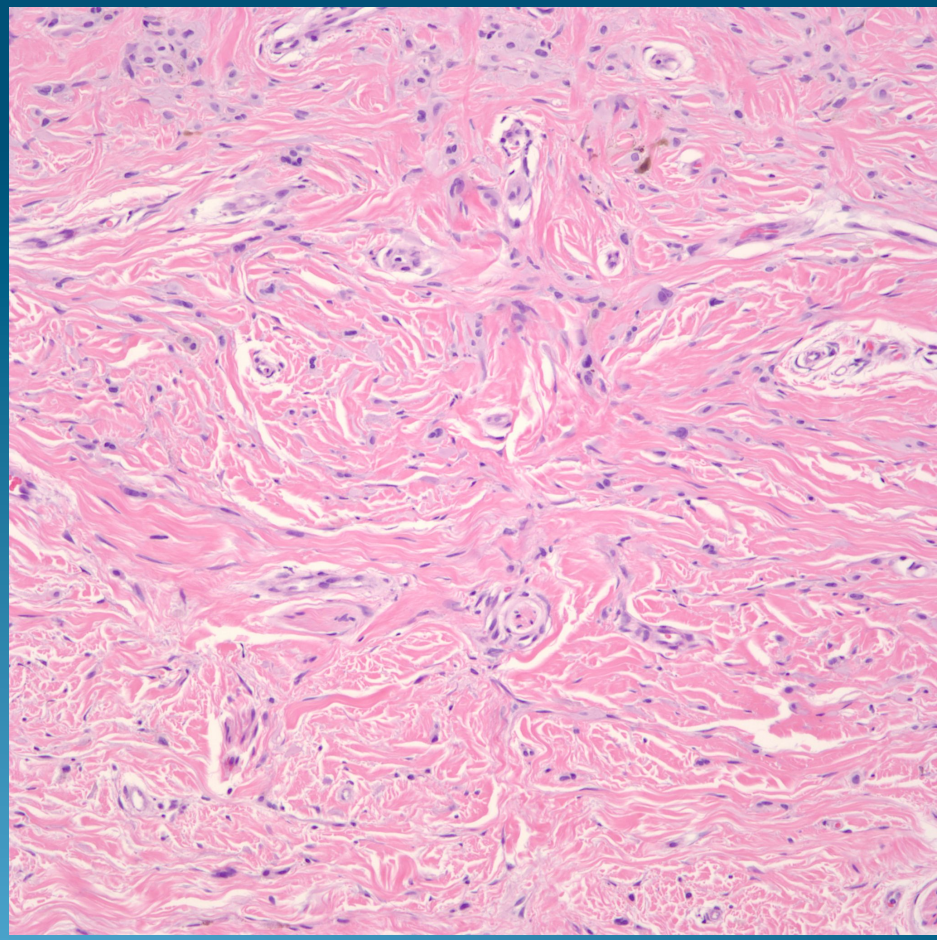

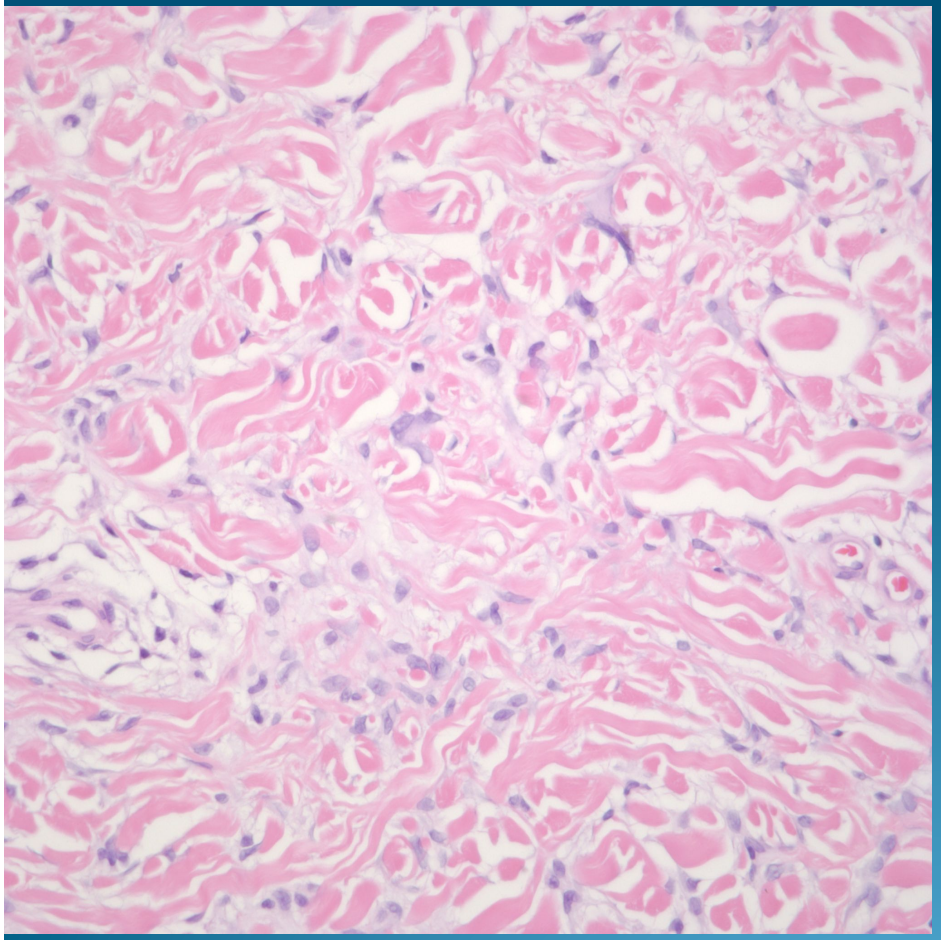

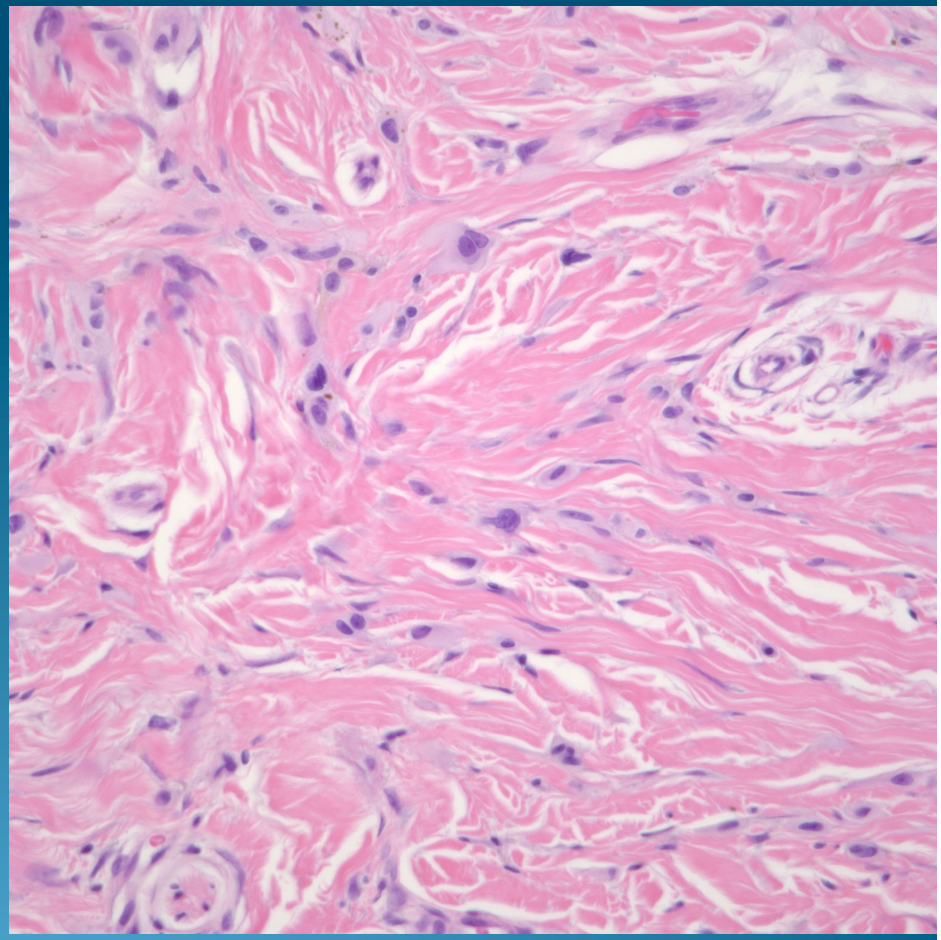

Dermatofibroma or Combined Nevus?

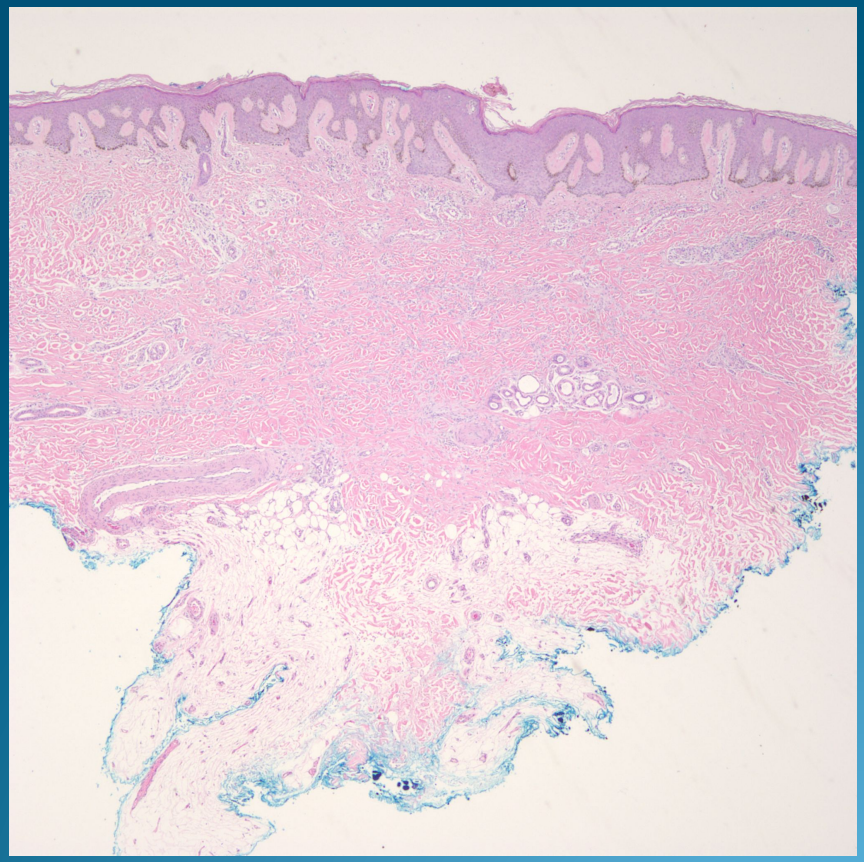

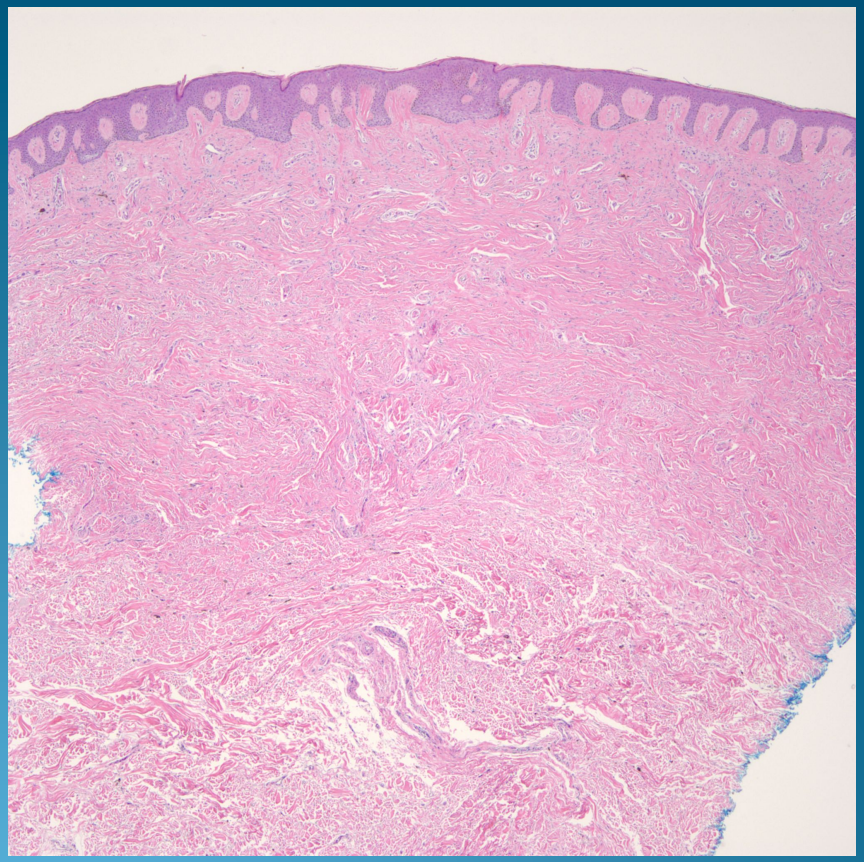

Dermatofibroma

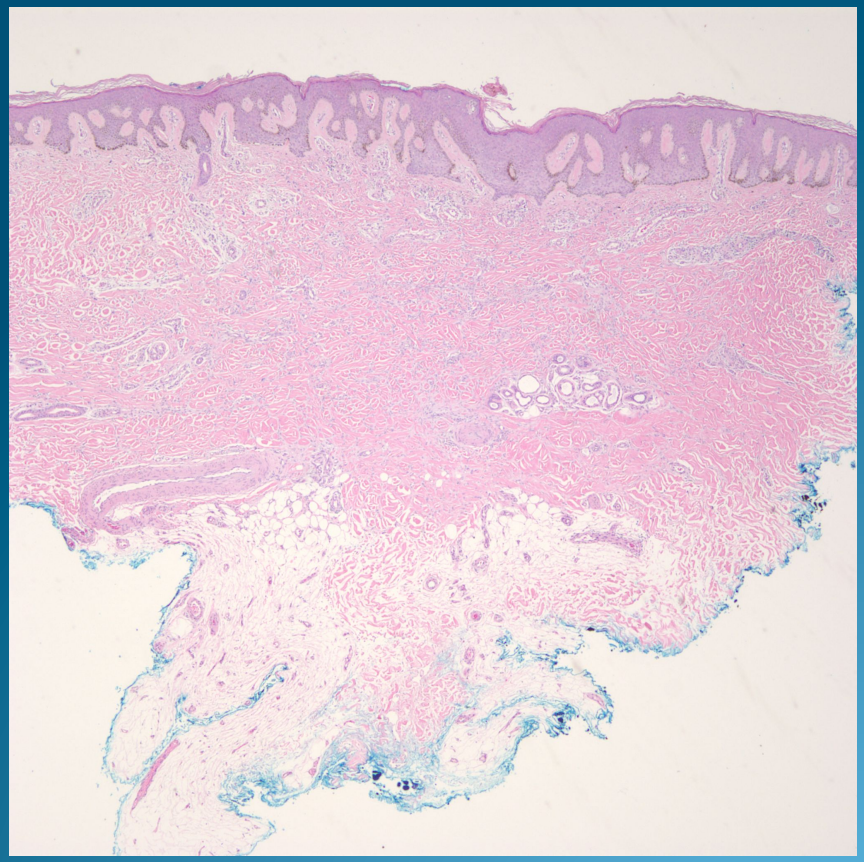

Combined Nevus

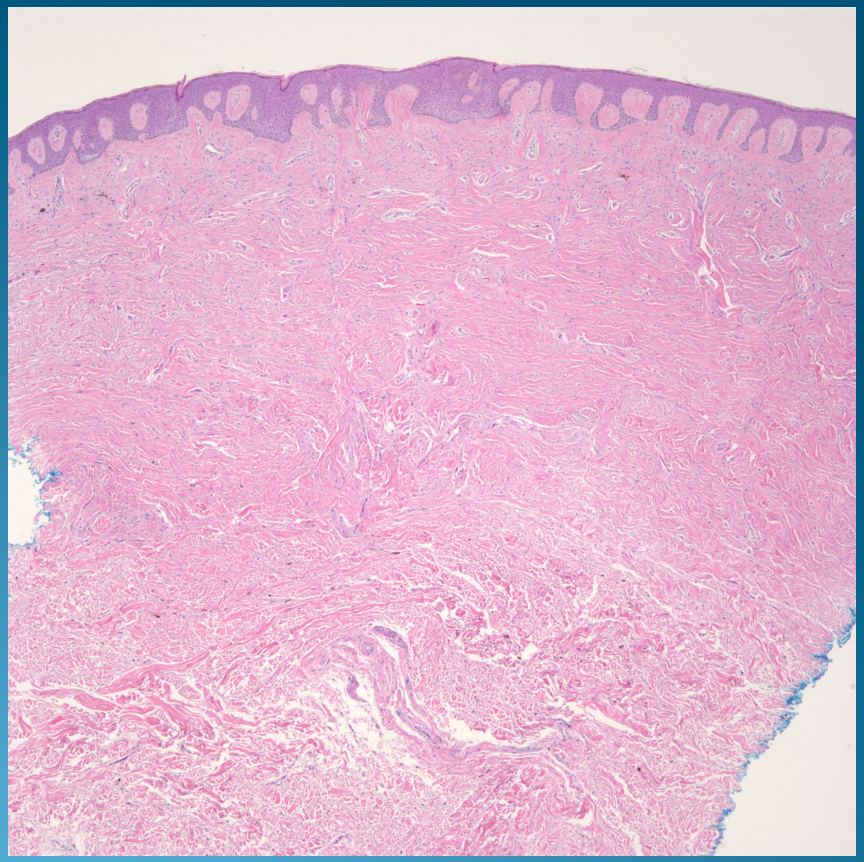

Dermatofibroma

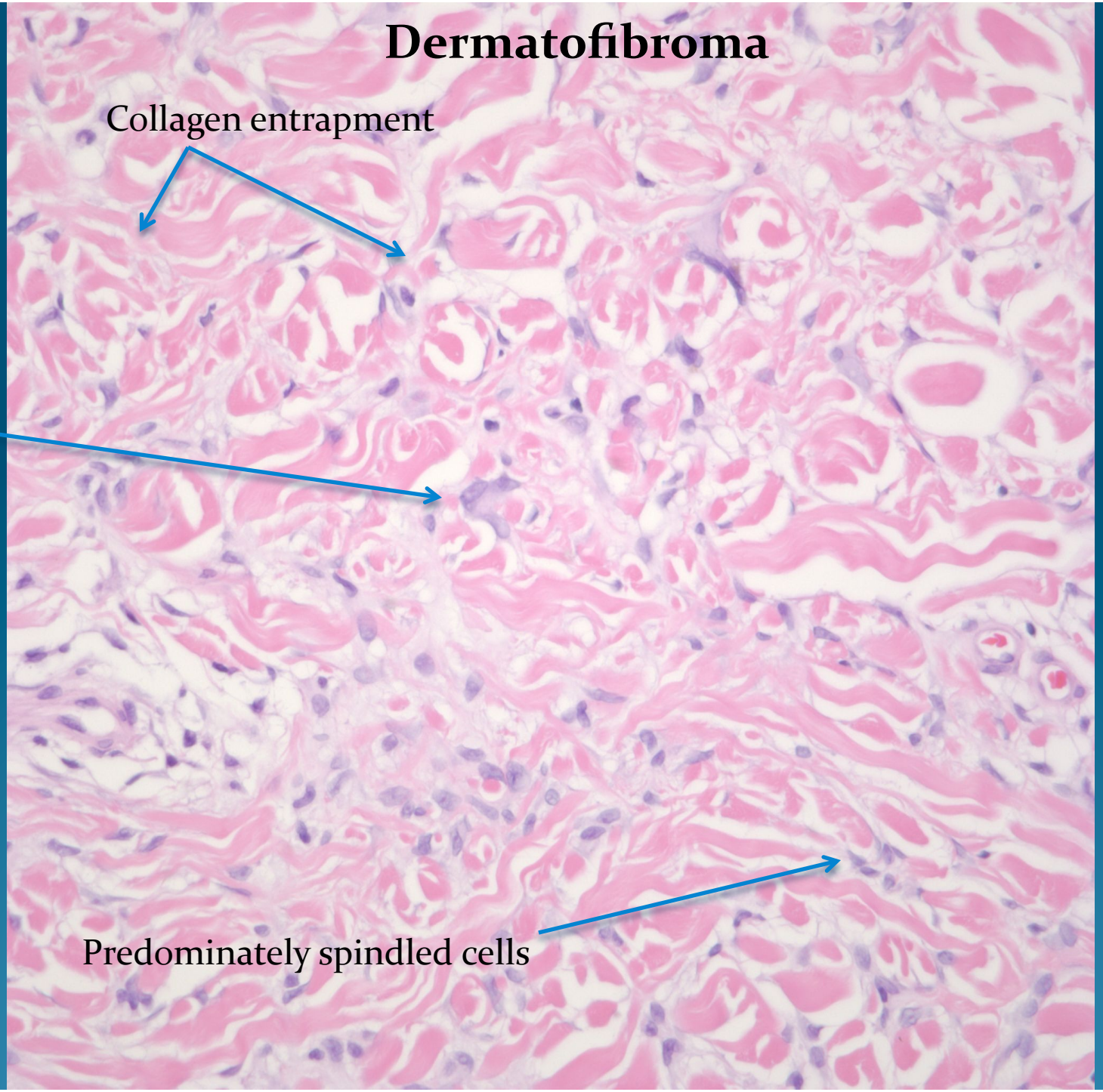

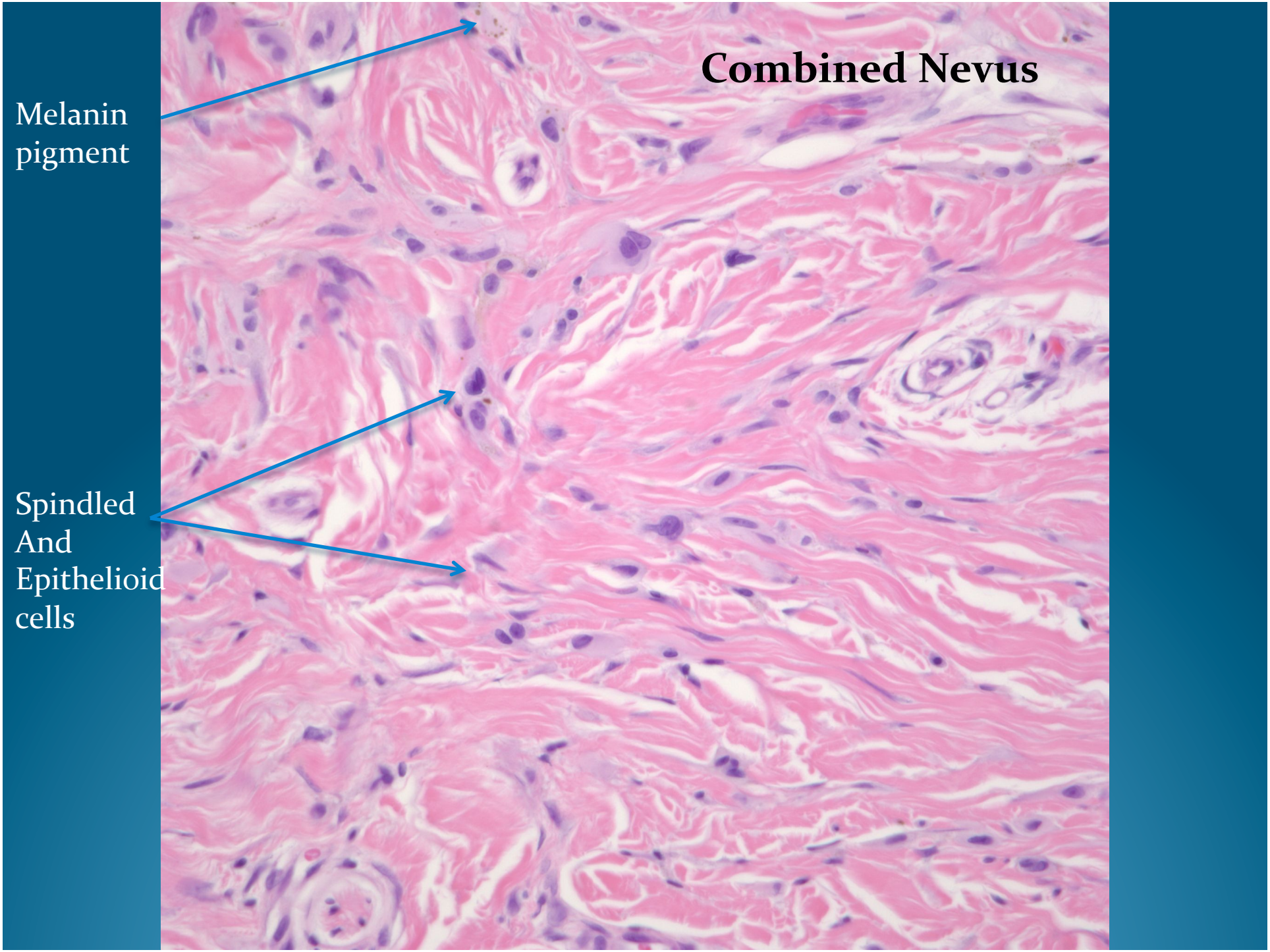
Combined Nevus
Melanin pigment
Spindled And Epithelioid cells
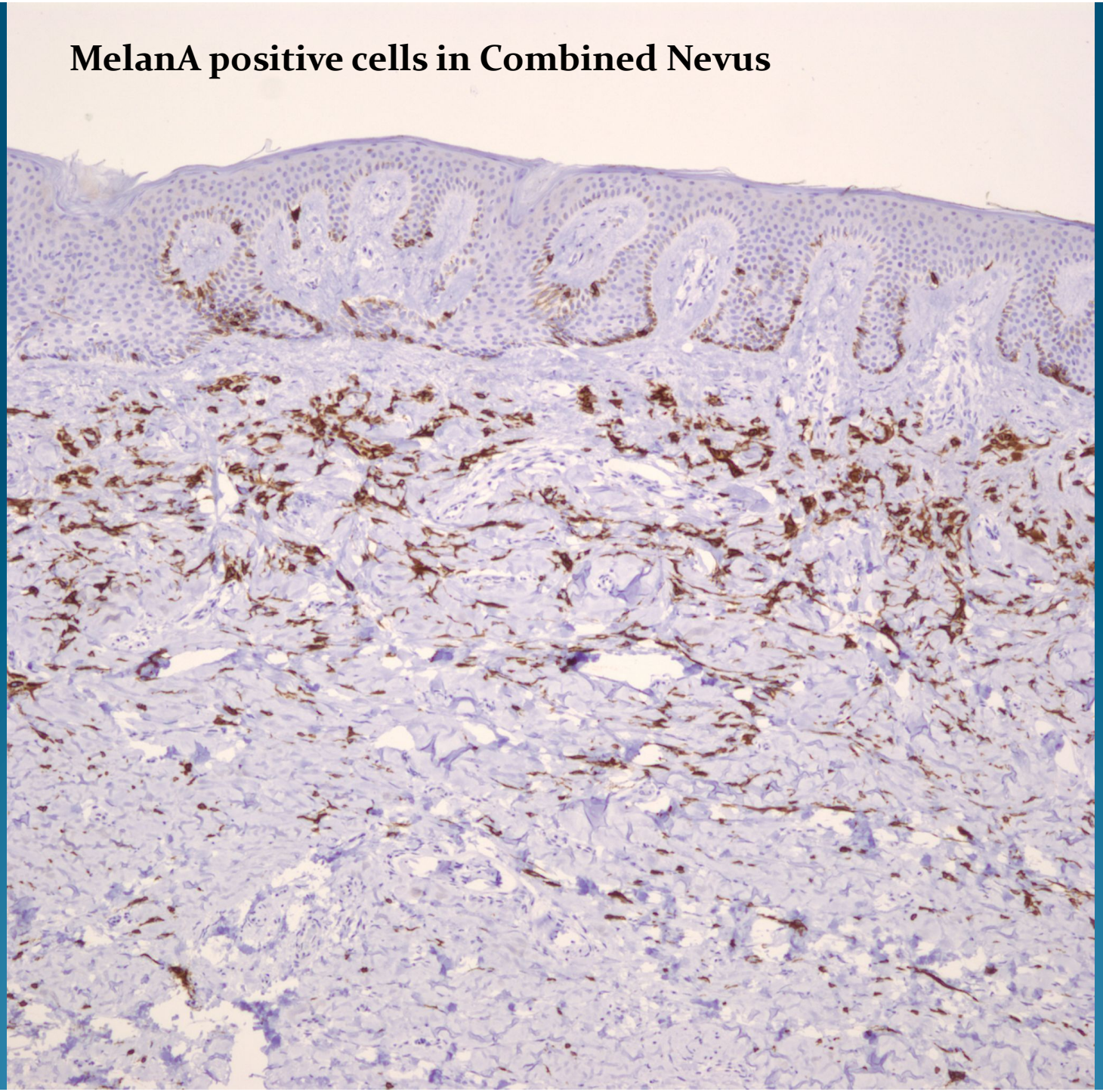
MelanA positive cells in Combined Nevus